NARAGONI CHENNAIAH 09/11/2020 11:14:32

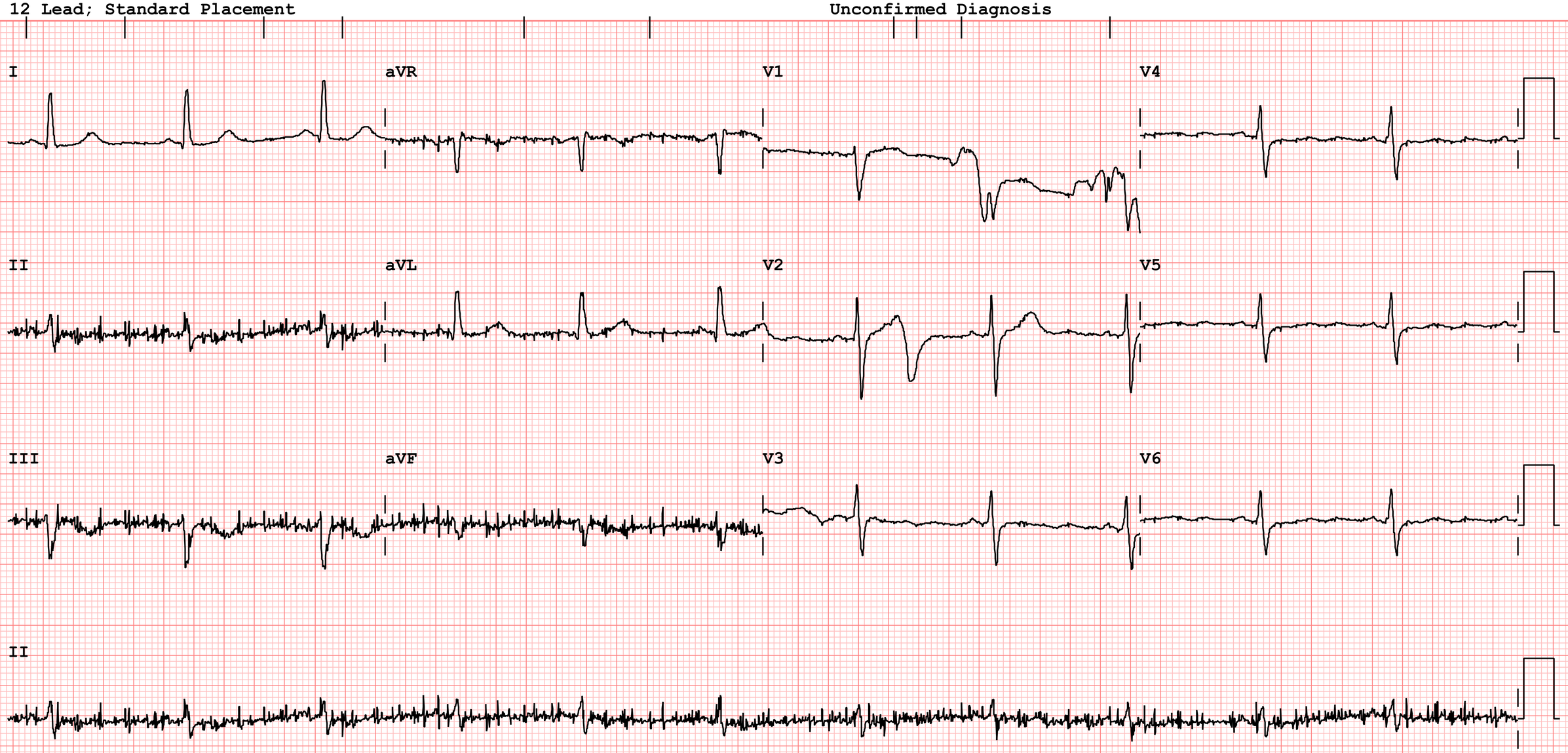
60 Years Male SRINIVASA HEART CENTRE,HNK,WGL.

Rate	68
RR	882
PR	139
QRSD	95
QT	428
QTcB	456
QTcF	446
--AXIS--	
P	2
QRS	-28
T	-42

. PACEMAKER SPIKES OR ARTIFACTS.....timing non-diagnostic
. SINUS RHYTHM.....normal P axis, V-rate 50- 99
. ABNORMAL R-WAVE PROGRESSION, LATE TRANSITION.....QRS area<0 in V5/V6
. INFERIOR INFARCT, AGE INDETERMINATE.....Q>35mS, T neg, II III aVF
. BASELINE WANDER IN LEAD(S) V1,V3,V4

- ABNORMAL ECG -

12 Lead; Standard Placement Unconfirmed Diagnosis



Device: Speed: 25 mm/sec Limb: 10 mm/mV Chest: 10.0 mm/mV F 60~ 0.15-150 Hz 100B CL P?